

PediatricsⁱⁿReview[®]

Sacral Dimples

Holly A. Zywicke and Curtis J. Rozzelle

Pediatrics in Review 2011;32;109

DOI: 10.1542/pir.32-3-109

The online version of this article, along with updated information and services, is located on the World Wide Web at:

<http://pedsinreview.aappublications.org/content/32/3/109>

An erratum has been published regarding this article. Please see the attached page for:

<http://pedsinreview.aappublications.org/>

<http://pedsinreview.aappublications.org/>

Data Supplement (unedited) at:

<http://pedsinreview.aappublications.org/http://pedsinreview.aappublications.org/content/suppl/2011/03/04/32.3.109.DC1.html>

Pediatrics in Review is the official journal of the American Academy of Pediatrics. A monthly publication, it has been published continuously since 1979. Pediatrics in Review is owned, published, and trademarked by the American Academy of Pediatrics, 141 Northwest Point Boulevard, Elk Grove Village, Illinois, 60007. Copyright © 2011 by the American Academy of Pediatrics. All rights reserved. Print ISSN: 0191-9601.

American Academy of Pediatrics

DEDICATED TO THE HEALTH OF ALL CHILDREN[™]



Sacral Dimples

Holly A. Zywicke, MD,*
Curtis J. Rozzelle, MD[†]

Author Disclosure
Drs Zywicke and Rozzelle have disclosed no financial relationships relevant to this article. This commentary does not contain a discussion of an unapproved/investigative use of a commercial product/device.

Objectives After completing this article, readers should be able to:

1. Explain the difference between open and closed neural tube defects.
2. Describe the characteristics of spinal skin dimples that warrant further evaluation.
3. Describe the characteristics of spinal skin dimples that do not warrant further evaluation.
4. Discuss the evaluation of spinal skin dimples and name the findings that suggest occult spinal dysraphism.
5. Discuss the neurosurgical treatment of occult spinal dysraphism.
6. Explain the natural history and clinical manifestations of occult spinal dysraphism.

Definitions

Neural tube defects are among the most common forms of birth defect, affecting 1 in every 1,000 pregnancies. (1)(2) These defects, which result from abnormal fusion of the neural tube during embryonic development, are placed into two broad categories: open and closed. Open neural tube defects are lesions in which brain, spinal cord, or spinal nerves are exposed through obvious defects of the meninges and skull or vertebral column. Examples are anencephaly, myelomeningocele, and meningocele. Closed neural tube defects are skin-covered lesions under which the nervous system structures have not formed normally. These include split cord malformation, dermal sinus tract, tethered spinal cord, and intraspinal lipoma (Table).

Spina bifida is an imprecise term often used to describe a variety of congenital spinal anomalies that range in consequence from insignificant to severe. Spina bifida occulta (SBO) is a radiographic finding that describes incomplete osseous fusion of the posterior elements. It may occur in conjunction with a cutaneous abnormality but is clinically benign and is considered a normal variant. (3) Occult spinal dysraphisms (OSDs) are much less common than SBO and encompass a variety of skin-covered neural tube defects. Because the neural structures are affected, however, neurologic impairment is common. Most forms of OSD have an associated overlying cutaneous abnormality.

Most open neural tube defects are diagnosed prenatally with ultrasonography and serum marker concentrations. Those defects not identified before delivery are apparent at birth. An OSD, on the other hand, is less obvious and may not be diagnosed until later in life, despite its presence at birth. The occult nature can be problematic because the clinical impairments associated with closed neural tube defects, which include paresis, spasticity, sensory disturbance, orthopedic deformity or contracture, and bowel and bladder dysfunction, often progress insidiously over time.

Diagnosis

More than 50% of OSDs are diagnosed when a dimple (Fig. 1) is noted in the lower spine/sacral region. Although the natural history of OSD is not fully understood, early diagnosis and intervention are believed to improve outcome in almost all cases. (4) Hence, the recognition of a suspicious skin dimple and identification of underlying anomalies with prompt radiographic evaluation and neurosurgical referral is crucial. However, not all dimples are associated with an OSD. Distinguishing between cutaneous stigmata associ-

*Division of Pediatric Neurosurgery, Department of Surgery, University of Alabama at Birmingham and Children's Hospital of Alabama, Birmingham, AL.

[†]Assistant Professor, Department of Surgery, Division of Pediatric Neurosurgery, University of Alabama at Birmingham and Children's Hospital of Alabama, Birmingham, AL.

Table. **Definitions**

Open Neural Tube Defects	
Anencephaly	An exposed rudimentary brainstem due to failed closure of the cephalic portion of the neural tube.
Myelomeningocele	Herniation of the spinal cord through an unfused portion of the spinal column.
Meningocele	Protrusion of the meninges through a spinal column opening.
Closed Neural Tube Defects	
Split Cord Malformation Diastematomyelia	Division of the spinal cord into two parts that are usually separated by bone or cartilage.
Dermal Sinus Tract±Inclusion Tumor	Incomplete dysjunction (separation of the cutaneous ectoderm and neuroectoderm), resulting in an epithelial-lined tract that terminates in neural structures.
Tethered Spinal Cord	Abnormal attachment of the lower end of the spinal cord to surrounding structures.
Lipomyelomeningocele or Spinal Cord Lipoma	Premature dysjunction allows mesodermal infiltration between cutaneous ectoderm and neuroectoderm, resulting in a tethered spinal cord attached to a benign fatty tumor in the back.

ated with OSD and innocent skin dimples can be difficult and may lead to costly and unnecessary tests or referrals. (5) Therefore, the focus of this review is to provide information on how to identify skin dimples that require further evaluation, what method of evaluation should be used, and when to refer to a specialist.

Most cutaneous stigmata associated with OSD are found in the midline overlying the spinal lesion. A finding of hypertrichosis, capillary hemangioma, atretic meningocele, subcutaneous mass (eg, lipoma), or a caudal appendage (Fig. 2) requires further investigation. Gluteal cleft anomalies other than dimples also have a weak

association with milder forms of OSD and warrant further evaluation. Therefore, a deviated or duplicated (“split”) gluteal cleft (Fig. 3) should raise concern for OSD, whether or not a dimple is present. The management of a “dimple” alone, however, demands greater diagnostic acumen because some dimples over the spine represent dermal sinus tracts, although most do not. Dermal sinus tracts are not classified as open neural tube defects because characteristically they do not feature overt meningeal, osseous, and cutaneous defects (despite potential communication between the skin and nervous elements). These skin-covered lesions are marked similarly to other OSDs with overlying dimples or other cutaneous stigmata. (6)

Clinical findings do not predict with certainty which dimples are associated with OSD. However, the following criteria have been found to differentiate best between dimples that require further evaluation and those that require only routine follow-up evaluation: multiple dimples, dimple diameter larger than 5 mm, location greater than 2.5 cm above the anal verge, and association of the dimple with other cutaneous markers. Review of the literature shows that 2% to 4% of all children have a dimple identified in the sacrococcygeal region, but only seven cases have ever been found to be associated with an OSD. (7) For those patients in whom a coccygeal dimple was found in conjunction with an OSD, most had more than one dimple. Notably, the second dimple often was found more rostrally along the spine (ie, cervical, thoracic, or lumbar). Hence, clinical examination should seek to identify dimple location and the number present.



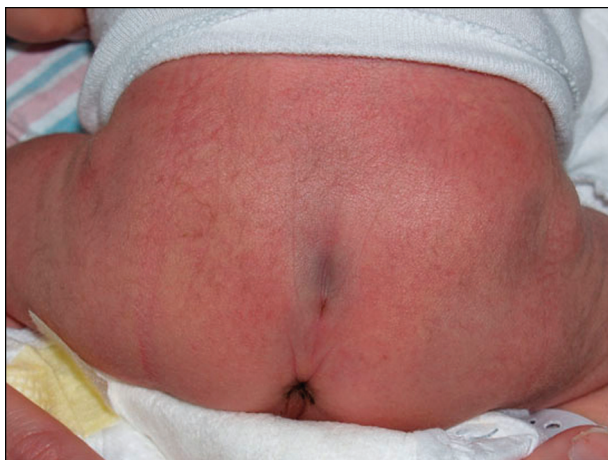

Figure 1. Solitary dimple whose location greater than 2.5 mm above the anus indicated the need for further evaluation, which revealed an occult spinal dysraphism requiring neurosurgical intervention.

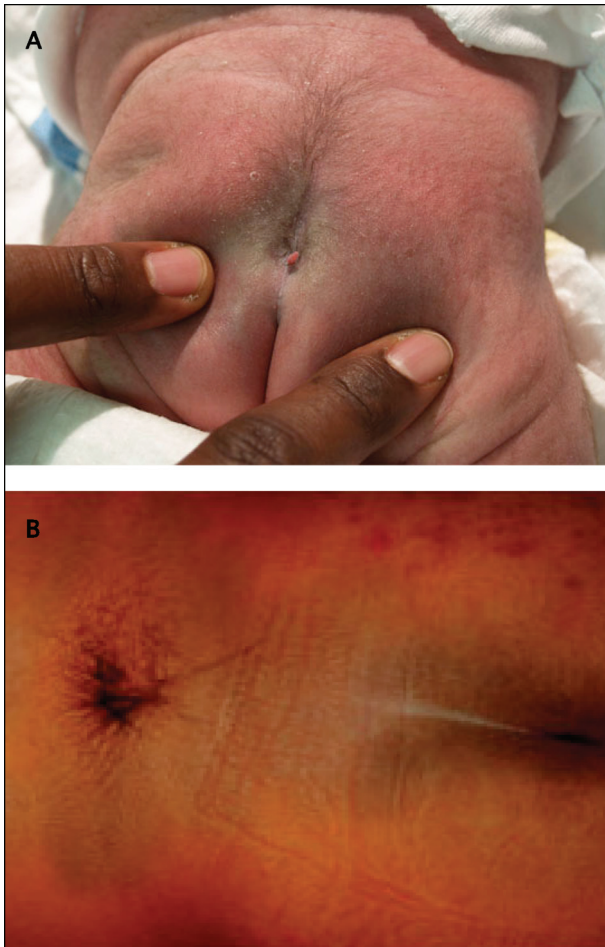

Figure 2. Cutaneous lesions. Skin dimples are often the cutaneous marking found with occult spinal dysraphism. However, multiple other markings can signify underlying spinal element malformation, including caudal appendage (A) and hypertrichosis (B).

Solitary sacrococcygeal pits located entirely within the gluteal cleft (Fig. 4) have no clinical significance and should be considered anatomic variations of normal. Typically, the coccyx is palpable beneath the dimple and intact skin can be seen at the base (Fig. 5). If there is difficulty discerning whether the lesion is covered completely by skin, otoscopic examination of the dimple often can determine if there is a bottom to the pit. Although most lesions occur in the midline, eccentric lesions (Fig. 6) are not in themselves abnormal unless occurring in conjunction with other lesions or outside the sacral spine. No radiographic evaluation or neurosurgical consultation is required; parental reassurance is the only intervention necessary.

In addition to a thorough inspection of the skin, the



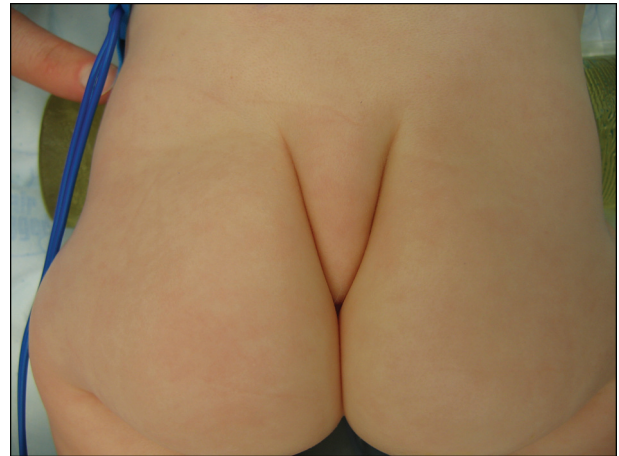

Figure 3. A duplicated gluteal cleft associated with occult spinal dysraphism.

pediatrician must perform a careful physical examination, with particular attention to the neurologic and orthopedic aspects. Associated orthopedic findings can include clubfeet, arthrogryposis (contracture of multiple joints leading to fixation of the joints in extension or flexion) of the lower extremities, and hip dislocation. Abnormal curvature of the spine, including kyphosis or scoliosis, also may be present. Abnormal neurologic or orthopedic examination findings indicate the need for further evaluation.

Management

When detailed history and physical examination raise the clinical suspicion for OSD, radiographic imaging should be obtained (Fig. 7). Either ultrasonography or magnetic resonance imaging (MRI) can be employed to evaluate



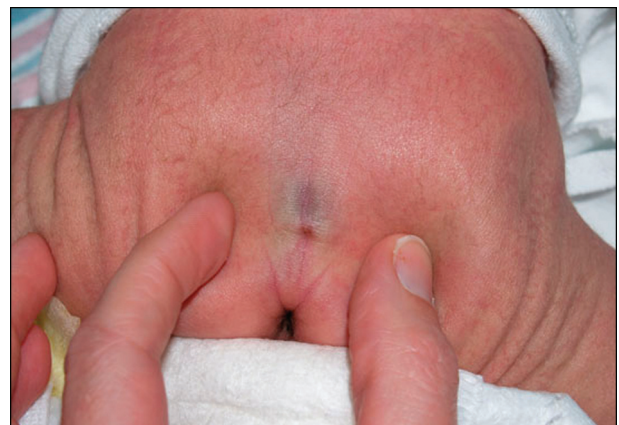

Figure 4. A prototypical benign sacral dimple that is located within the gluteal cleft (less than 2.5 cm above the anus) and solitary.



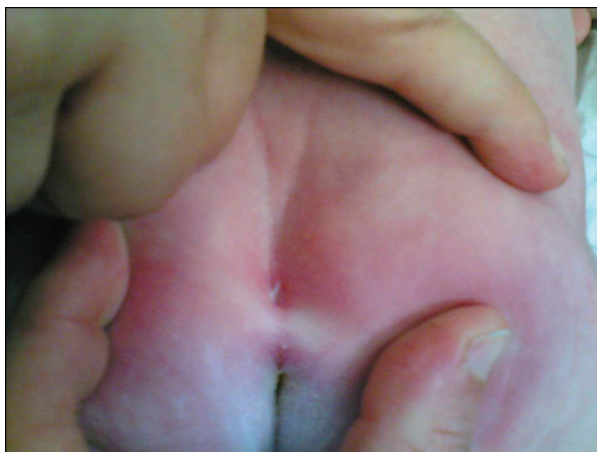

Figure 5. Solitary sacrococcygeal dimple that demonstrates complete covering with skin over the entire dimpled area when the skin is stretched laterally and, therefore, is not an occult spinal dysraphism-associated lesion.

OSD. Ultrasonography of the lumbosacral spine generally is useful only in children younger than 3 months of age because ossification of the vertebral arches has not yet occurred. (8) However, the decision to use ultrasonography versus MRI (for children of any age) as first-line imaging appears somewhat institution-dependent. In one study of a pediatric population who had sacrococcygeal cutaneous lesions, a discordance rate of 17% between ultrasonography and MRI studies was found in which ultrasonography suggested an OSD while MRI yielded normal results. (9) Pediatricians, therefore, should be aware of the possible discrepancy in findings with these imaging modalities and know which study is most appropriate at their respective institutions.

Spinal ultrasonography can assess the level of the conus medullaris, the diameter and echogenicity of the filum terminale, and the position and movement pattern of the spinal cord and nerve roots. Abnormal findings can include a low-lying conus, in which the tip is below the level of the second lumbar vertebral body; a filum terminale diameter greater than 2 mm; and a posteriorly positioned or nonmobile cord, which can indicate tethering. If ultrasonographic findings are abnormal, MRI of the spine is indicated. Findings on MRI vary, based on the type of OSD present. In general, MRI is more reliable and exact in diagnosing OSD.

Neurosurgical referral is appropriate if radiographic evaluation reveals any spinal abnormality. Consideration for early referral (before imaging) is appropriate for dimples superior to the gluteal cleft, especially if any discharge is observed or reported. Such dimples are the



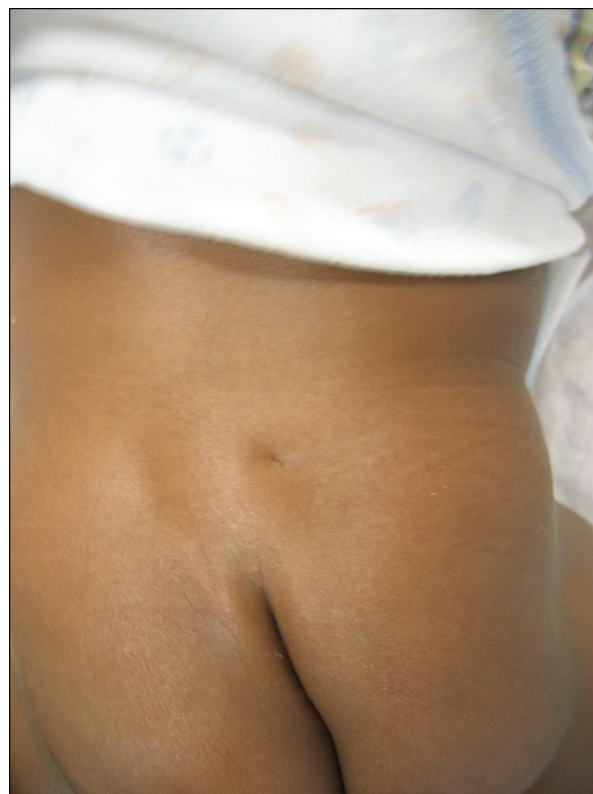

Figure 6. A right eccentric dimple that occurs outside of the midline but does not carry a high degree of suspicion for an occult spinal dysraphism because it is an isolated sacrococcygeal lesion.

hallmark of dermal sinus tracts that predispose the patient to bacterial meningitis or intraspinal abscess. (10) Surgical intervention is aimed at untethering the spinal cord and removing abnormal tissue, when present.

Prognosis

Almost all neurosurgical referrals for suspected OSD in children younger than 1 year of age are for evaluation of a dimple. Although the natural history of OSD is somewhat unpredictable, the overall risk of neurologic compromise increases with time. Neurologic deficits can be difficult to identify in young children because the onset of dysfunction is generally insidious and occurs about the same time as expected neurologic function development (eg, crawling, walking, standing). Accordingly, OSD deficits may be mistaken for delayed accrual of normal function, and irreversible damage may occur before symptomatic manifestation. The reasons for neurosurgical referral for children older than 1 year of age suspected of having OSD include chronic urinary tract infections, lower limb deformity (eg, foot drop,

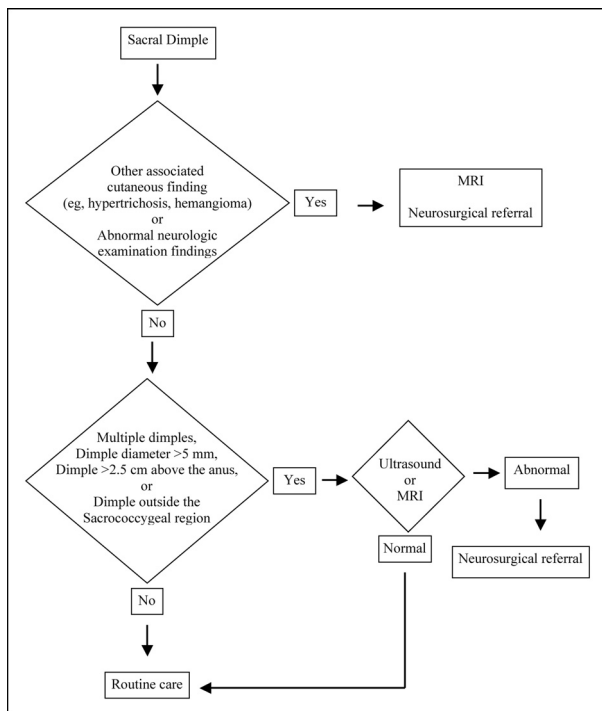

Figure 7. An algorithm for evaluation of dimples overlying the neural axis. MRI=magnetic resonance imaging

weakness or atrophy in a lower extremity, talipes equinovarus, or dragging one foot), bowel/bladder dysfunction, pain, and lower extremity spasticity or paresis. However, careful inspection of this population often reveals subtle cutaneous stigmata. Therefore, it is important for the pediatrician to be vigilant in searching for midline skin anomalies. Even as common a condition as primary nocturnal enuresis warrants careful examination for midline skin anomalies.

Conclusion

Early diagnosis of OSD often comes from identification of spinal skin dimples. Recognition of suspicious lesions is important to reduce the risk of neurologic, urologic, and orthopedic dysfunction. During examination, the pediatrician should not only look for dimples along the spine but also for other markings such as abnormal hair growth, asymmetric gluteal creases, dermal sinuses/dimples/pits, hyper- or hypopigmentation, capillary hemangiomas, skin tags, and subcutaneous fatty masses that are associated with OSDs. Any lesion along the spine outside of the sacrococcygeal region or identification of more than one skin marking anywhere along the spine warrants further evaluation, including radiographic im-

aging and neurosurgical referral. (11) Optimal outcome is most likely with early diagnosis and surgical intervention.

Summary

- Spinal skin dimples and other cutaneous markings located outside of the sacrococcygeal region are associated most often with closed neural tube defects or OSD.
- The presence of more than one skin dimple anywhere along the neural axis is an indicator of the likely presence of OSD.
- The neurologic deficits associated with OSD are progressive and frequently not detected until permanent dysfunction has been sustained when diagnosed later in life.
- Early neurosurgical intervention is believed to prevent or halt progression of neurologic deficits due to spinal cord tethering.

References

1. Wiswell TE, Tuttle DJ, Northam RS, Simonds GR. Major congenital neurologic malformations. A 17-year survey. *Am J Dis Child.* 1990;144:61–67
2. Williams LJ, Rasmussen SA, Flores A, Kirby RS, Edmonds LD. Decline in the prevalence of spina bifida and anencephaly by race/ethnicity: 1995–2002. *Pediatrics.* 2005;116:580–586
3. Boone D, Parsons D, Lachmann SM, Sherwood T. Spina bifida occulta: lesion or anomaly? *Clin Radiol.* 1985;36:159–161
4. Soonawala N, Overweg-Plandsoen WCG, Brouwer OF. Early clinical signs and symptoms in occult spinal dysraphism: a retrospective case study of 47 patients. *Clin Neurol Neurosurg.* 1999;101:11–14
5. Medina LS, Crone K, Kuntz KM. Newborns with suspected occult spinal dysraphism: a cost-effectiveness analysis of diagnostic strategies. *Pediatrics.* 2001;108:e101–e108
6. Ackerman LL, Menezes AH. Spinal congenital dermal sinuses: a 30-year experience. *Pediatrics.* 2003;112:641–647
7. Weprin BE, Oakes WJ. Coccygeal pits. *Pediatrics.* 2000;105:e69–e73
8. Szyzsko TA, Watson M. The value of ultrasonographic examination of the lumbar spine in infants with specific reference to cutaneous markers of occult spinal dysraphism. *Clin Radiol.* 2005;60:935
9. Sasani M, Asghari B, Asghari Y, Afsharian R, Ozer AF. Correlation of cutaneous lesions with clinical radiological and urodynamic findings in the prognosis of underlying spinal dysraphism disorders. *Pediatr Neurosurg.* 2008;44:360–370
10. Bhatia S, Gullu MS, Date NB, Muzumdar D, Muranjan MN, Lahiri KR. Anterior sacral pyoceles with meningitis: a rare presentation of occult spinal dysraphism with congenital dermal sinus. *J Child Neurol.* 2010;25:1393–1397
11. Hall DE, Udvarhelyi GB, Altman J. Lumbosacral skin lesions as markers of occult spinal dysraphism. *JAMA.* 1981;246:2606

PIR Quiz

Quiz also available online at <http://pedsinreview.aappublications.org>.

11. Which of the following is the best example of an open neural tube defect?
 - A. Anencephaly.
 - B. Dermal sinus tract.
 - C. Diastematomyelia.
 - D. Spinal cord lipoma.
 - E. Tethered spinal cord.
12. Among the following, the child *most* likely to benefit from early referral to a neurosurgeon is:
 - A. 1-month-old who has an eccentric sacral dimple.
 - B. 1-week-old who has a solitary sacrococcygeal pit.
 - C. 2-month-old who has a sacrococcygeal dimple.
 - D. 3-month-old who has a dimple superior to the gluteal cleft with discharge.
 - E. 3-week-old who has a palpable coccyx beneath the dimple.
13. An 8-month-old girl presents to your clinic with multiple dimples superior to the gluteal cleft, and you suspect OSD. Among the following, the *most* appropriate next step in her evaluation is:
 - A. Computed tomography scan of the spine.
 - B. Lumbar puncture.
 - C. Magnetic resonance imaging of the spine.
 - D. Ultrasonography of the spine.
 - E. Radiographs of the spinal column.
14. A father brings his 6-year-old son to you for evaluation of nocturnal enuresis and occasional daytime wetting. On physical examination, you note a sacral dimple. Among the following, the feature *most* concerning for OSD is:
 - A. Eccentric sacral location of the dimple.
 - B. History of one urinary tract infection.
 - C. Hypertrophy of one foot.
 - D. Spasticity of the lower extremities.
 - E. Truncal hypotonia.
15. Of the following, the feature that *best* distinguishes a dimple associated with OSD is:
 - A. Cutaneous marker associated with the dimple.
 - B. Greater than 3 mm maximal dimension.
 - C. Location greater than 1 cm above the anus.
 - D. Sacrococcygeal location.
 - E. Single dimple.

Sacral Dimples
Holly A. Zywicke and Curtis J. Rozzelle
Pediatrics in Review 2011;32;109
DOI: 10.1542/pir.32-3-109

Updated Information & Services

including high resolution figures, can be found at:
<http://pedsinreview.aappublications.org/content/32/3/109>

References

This article cites 11 articles, 7 of which you can access for free at:
<http://pedsinreview.aappublications.org/content/32/3/109#BIBL>

Subspecialty Collections

This article, along with others on similar topics, appears in the following collection(s):
Neurologic Disorders
http://pedsinreview.aappublications.org/cgi/collection/neurologic_disorders
Fetus and Newborn Infant
http://pedsinreview.aappublications.org/cgi/collection/fetus_newborn_infant

Permissions & Licensing

Information about reproducing this article in parts (figures, tables) or in its entirety can be found online at:
[/site/misc/Permissions.xhtml](http://site/misc/Permissions.xhtml)

Reprints

Information about ordering reprints can be found online:
[/site/misc/reprints.xhtml](http://site/misc/reprints.xhtml)

American Academy of Pediatrics

DEDICATED TO THE HEALTH OF ALL CHILDREN™



5. A 7-year-old girl presents with a 3-day history of bruising and an episode of epistaxis lasting 30 minutes. On physical examination, the only abnormalities are scleral icterus, widespread bruising, and cutaneous as well as mucosal petechiae. Laboratory results include a platelet count of $3 \times 10^3/\mu\text{L}$ ($3 \times 10^9/\text{L}$), hemoglobin of 7.8 g/dL (78 g/L), white blood cell count of $12.9 \times 10^3/\mu\text{L}$ ($12.9 \times 10^9/\text{L}$), absolute neutrophil count of $8.8 \times 10^3/\mu\text{L}$ ($8.8 \times 10^9/\text{L}$), and mean corpuscular volume of 86 fL. Urinalysis is negative for red blood cells. The *most* appropriate next study is:
- A. Antiplatelet antibodies.
 - B. Bone marrow aspirate.
 - C. Direct antiglobulin (Coombs) test.
 - D. Flow cytometry on peripheral blood.
 - E. Serum blood urea nitrogen and creatinine assessment.

Corrections

The caption for Figure 2 in the article entitled “Focus on Diagnosis: Urine Electrolytes” in the February issue of the journal (*Pediatr Rev.* 2011;32:65–68) is incorrect. The correct caption should read, “A graphic illustration of a positive urine anion gap, with the number of unmeasured anions exceeding the number of unmeasured cations. When this situation occurs in the context of metabolic acidosis, it is consistent with renal tubular acidosis, indicating an impaired ability to excrete protons in the urine as ammonium.” We regret the error.

The caption for Figure 1 in the article entitled “Sacral Dimples” in the March issue of the journal (*Pediatr Rev.* 2011;32:109–114) is incorrect. The correct caption should read, “Solitary dimple whose location is greater than 2.5 cm above the anus indicated the need for further evaluation. . . .” We regret the error.

rection, but not far enough to consider broader community concerns.

3. Prestige and ego. Some neonatologists (including the acclaimed father of neonatology) admit that this factor is a motivation in some cases of overtreatment. (9)

4. Indirect and direct application of the law. Many wrongly believe that Baby Doe regulations demand more than what is actually required. (10)

5. Profitability. The market and CMS rates help to contribute to a culture of disproportionate spending. Many hospitals are building NICUs because of this profitability. Lantos and Meadow (11) make this argument in some detail. For example, they cite a study that showed that from 1980 to 1995 the number of hospitals grew by 99%, the number of NICU beds by 138%, and the number of neonatologists by 268%. By contrast, the growth in needed NICU bed days was only 84%.

If clinicians accept the central argument of this article and its applicability to the NICU, attacking the previously cited problems is a good starting point.

References

1. American Academy of Pediatrics Committee on Child Health Care Financing. Principles of child health care financing. *Pediatrics*. 1988;102:994–995
2. Camosy C. *Too Expensive to Treat?—Finitude, Tragedy, and the Neonatal ICU*. Grand Rapids, MI: Wm. B. Eerdmans Press; 2010
3. Camosy C. Common ground on surgical abortion?—Engaging Peter Singer on the moral status of potential persons. *J Med Philos*. 2009;33:577–593
4. American Academy of Pediatrics Committee on Pediatric Workforce. Nondiscrimination in pediatric health care. *Pediatrics*. 2007;120:922
5. Pellegrino E. The goals and ends of medicine: how are they to be defined? In: Hanson MJ, Callahan D, eds. *The Goals of Medicine: The Forgotten Issue in Health Care*

Reform. Washington, DC: Georgetown University Press; 1999:55–68

6. Nuffield Council on Bioethics. *Critical Care Issues in Fetal and Neonatal Medicine: Ethical Issues*. London, United Kingdom: Nuffield Council on Bioethics; 2006. Accessed February 2011 at: [http://www.nuffieldbioethics.org/sites/default/files/CCD%20web%20version%2022%20June%2007%20\(updated\).pdf](http://www.nuffieldbioethics.org/sites/default/files/CCD%20web%20version%2022%20June%2007%20(updated).pdf)
7. Lantos J, Meadow W. Changes in mortality for extremely low birth weight infants in the 1990s: implications for treatment decisions and resource use. *Pediatrics*. 2004; 113:1226
8. Guillemin JH, Holmstrom LL. The sanctity of newborn life: aggressive intervention. In: *Mixed Blessings: Intensive Care for Newborns*. New York, NY: Oxford University Press; 1986: 114–115
9. Silverman WA. Overtreatment of neonates? A personal retrospective. *Pediatrics*. 1992;90:971
10. Stanley JM. *The Appleton Consensus: Suggested International Guidelines for Decisions to Forego Medical Treatment*. Vol. 15. London, United Kingdom: British Medical Association; 1989:129
11. Lantos J, Meadow W. *Neonatal Bioethics*. Baltimore, MD: Johns Hopkins University Press; 2006: 31, 131

Correction

In the article entitled “Sacral Dimples” in the March issue (*Pediatr Rev*. 2011;32:109–114), Figure 1 inadvertently contains the wrong picture. The image in this correction should be substituted, and the caption should read, “Solitary dimple whose location greater than 2.5 cm above the anus indicated the need for further evaluation, which revealed an occult spinal dysraphism requiring neurosurgical intervention.” Also, Figures 2A and 4 of the same article are published through the courtesy of Janelle Aby, MD. We regret the error.

